



1/68 S/F Sunder Vihar, New Delhi – 110087
www.diyamedicare.org



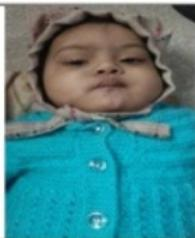

Beneficiary Form

Name: MAST.VIDHAN Age: 9 MONTHS Sex: MALE DATE:01/12/2023

Brief details about the Beneficiary: Mast.Vidhan 9 Months old boy suffering from Congenital Heart Defect, Complete AV Canal Defect, Large inlet VSD, Dilated LA/LV. He needs early surgery of AV Canal Repair Closure to save his life. There are 5 members in the family and father is the only earning member. He is a farmer. His monthly income is Rs 7,000 /-. The treatment is going to be in Max Super Speciality Hospital, under the supervision of Dr. Himanshu Pratap (M.S M.Ch Principal Consultant Neonatal & Congenital Heart Surgery). The total estimate is Rs.4, 00,000 /- for the surgery. His family is not in a position to bear the expenses of his treatment.

About the Family:

| | | | | | | | |
|------------------|--------------------|-----|-------------------|-----|-------------------|---------------------|-----------|
| Father's Name | Mr. Dipendra Kumar | Age | 44 | Edu | 12 th | Occupation | Farmer |
| Mother's Name | Mrs. Vidhi | Age | 34 | Edu | B.A | Occupation | Housewife |
| Family Member's | 5 Members | | No. of Children's | | 3 | No. of school going | 2 |
| Earning Member's | 1 | | Monthly Income | | 7,000/- per month | Belongs to | MEERUT |

Medical Treatment

Hospital/Institution Name: Max Super Speciality Hospital

Address: Press Enclave Road, Saket, New Delhi- 110017

Diagnosis: Congenital Heart Defect, Complete AV Canal Defect, Large inlet VSD, Dilated LA/LV

Treatment Required: AV Canal Repair Closure

Reg No:

Total (approx.) Treatment/Surgery 4,00,000/- RS

Reason for which sponsorship required: Surgery: Treatment:

Declaration:

I hereby declare that the information given above is true and I am not in position to afford expenditure expenses.

DIPENDRA

Signature of Parents/ Guardian

Dr. Himanshu Pratap
MBBS, MS, MCh (CTVS)
Principal Consultant
Neonatal & Congenital Heart Surgery
Max Super Speciality Hospital (East Block)
(A Unit of Devki Devi Foundation)
2- Press Enclave Road, Saket, New Delhi-110 017

Authorized Signatory

Diya Medicare Foundation is Registered Trust
Donation to Diya Medicare Foundation is eligible for deduction under Section 80 G of the Income Tax Act, 1961.

Date: 1/12/2023

To,

Diya Medicare Foundation

New Delhi

Dear Sir/Madam

This is to certify that Mast. Vidhan, 9 Months old male, is suffering from congenital heart Defect, Complete AV Canal Defect, Large inlet VSD, Dilated LA/LV. Patient will need Complete AV Canal Repair Closure Surgery. The approximate cost of the procedure would be Rs.4 Lac (FOUR LAKH ONLY).

The family requires finance assistance from Diya Medicare Foundation for said amount (Rs. 4,00,000 only /-) for the same so kindly help them in all possible way.



Dr. Himanshu Pratap

M.S M.Ch.

Principal Consultant

Neonatal & Congenital Heart Surgery

Max Heart and Vascular Institute

New Delhi, India

Dr. Himanshu Pratap

MBS, MS, MCh (CTVS)

Principal Consultant

Neonatal & Congenital Heart Surgery

Max Super Speciality Hospital (East Block)

(A Unit of Devki Devi Foundation)

2, Press Enclave Road, Saket, New Delhi-110 017

DMC Regn. No. 35474

Max Super Speciality Hospital, Saket

(East Block) - A Unit of Devki Devi Foundation

(Devki Devi Foundation registered under the Societies Registration Act XXI of 1860)

Regd. Office: 2, Press Enclave Road, Saket, New Delhi-110 017

For medical service queries or appointments, call: +91-11 2651 5050

Fax: +91-11-2651 0050

www.maxhealthcare.in



Organization Accredited by
Joint Commission International



H-2007-0005
Feb 6, 22 - Feb 5, 26
Since Feb 6, 2007

MC-2714

Page 1 of 1

Patient Name: Mast. Vidhan .
 Age / Sex: 0 year(s) 9 month(s) 8 day(s) /Male
 MaxId: SKDD.1028234
 Doctor Name: Dr. Munesh Tomar
 Department Paediatrics Cardiology

Location: Saket (DDF)
 Date: Thursday, November 30, 2023 3:22 PM
 Invoice No: SKCS4312608
 Referred By: SELF
 Speciality Paediatrics Cardiology

Weight: 6.70 Kg BMI: Pulse: 130/min SpO2: 84 %age

Allergy: No Known Allergy

Chief Complaints and History of Present Illness

Evaluated in Meerut 1st week of November
 Diagnosed as: Trisomy 21 with inlet VSD
 Planned for surgical closure (early)
 started on Furoxed and Aldactone

Physical Examination

cardiomegaly
 ejection systolic murmur
 Facial dysmorphism

Provisional Diagnosis

ECHO(DETAILED REPORT WITH PATIENT)
 •CONGENITAL HEART DISEASE
 •PARTIAL AV CANAL DEFECT
 •NONRESTRICTIVE INLET VSD SHUNTING LEFT TO RIGHT
 •PFO WITH LEFT TO RIGHT SHUNT
 •MILD MR (CENTRAL JET)
 •CLEFT IN MITRAL VALVE
 •DILATED LA/LV
 •NORMAL BIVENTRICULAR FUNCTION
 •BILATERAL SVC,LEFT SVC TO CORONARY SINUS
 •HYPERKINETIC PAH

Advice

FEEDING AS ADVISED
 SYP FUROXED 0.6ML TWICE DAILY
 TAB ALDACTONE 25 MG 1/4TH TAB TWICE DAILY
 EARLY SURGERY



Dr. Munesh Tomar
 Director-Pediatric Cardiology
 DMC No. :006149

Organisation Accepted by
 2007 Curriculum International

